# Images in Paediatrics Incidental diaphragmatic hernia in an infant with cough

### Taha I Yousif, Amna Ibrahim, Montasser Nadeem

Our Lady's Children's Hospital, Crumlin, Dublin 12, Ireland

An 11-month-old boy was referred from local hospital with acute onset of cough. An area of translucency behind the heart was incidentally noticed in chest X-ray (Figure 1), with diaphragmatic hernia being reported on contrast imaging.

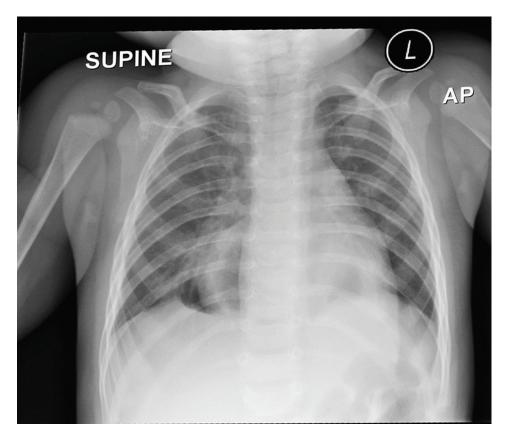

Figure 1 - An area of translucency behind the heart; diaphragmatic hernia

### **Correspondence to:**

Dr Taha I Yousif, MRCPI, DCH, Diploma in Paediatrics Asthma (UK), Paediatrics Department, National Children Hospital, Tallaght, Dublin, Ireland. Tel: 00353 876329319 Email: drtaha@rcpi.ie

#### How to cite this article:

Yousif TI, Ibrahim A, Nadeem M. Incidental diaphragmatic hernia in an infant with cough. Sudan J Paediatr 2015; 15(2): 78 - 79.



In the present case, diaphragmatic hernia, which was diagnosed by chest X-ray done for another reason, is in accordance with that previously described in the literature. Congenital diaphragmatic hernia occurs in 4.8/10,000 live births [1]. It typically presents in the immediate neonatal period with respiratory distress [1]; however delayed presentation as an incidental finding on chest CT scans in adults has been reported [2].

## References

- 1. Banac S1, Ahel V, Rozmanić V, Gazdik M, Saina G, Mavrinac B. Congenital diaphragmatic hernia in older children. Acta Med Croatica 2004;58(3):225-228.
- Bianchi E, Mancini P, De Vito S, Pompili E, Taurone S, Guerrisi I, et al. Congenital asymptomatic diaphragmatic hernias in adults: a case series. J Med Case Rep 2013; 7: 125. http://doi.org/10.1186/1752-1947-7-125